

**Date:** 19.08.2023; 1402/05/28

**Patient's Name:** S.S

**Responsible Physician:** Dr.Omranipour

**Patient presentation:** A 49 year-old woman with history of colorectal cancer when she was 13 (She underwent resection, Chemotherapy and Radiotherapy) and history of right Breast cancer in 1387 (She underwent BSC, SLNB, Chemotherapy, Radiotherapy, Tamoxifen intake and TAH-BSO)

Now she has recurrence in right Breast (Luminal, Ki67: 20%), left Breast (Luminal, Ki67: 25-40%) and left Axillary Lymph node.

**PET scan:** C5, Rib and Pelvic involvement.

**Question:**

Does she need primary site surgery or not?

**Recommended plan:**

- 1- Radiotherapy consultation for skeletal lesion.
- 2- Chemotherapy/ Hormone therapy.

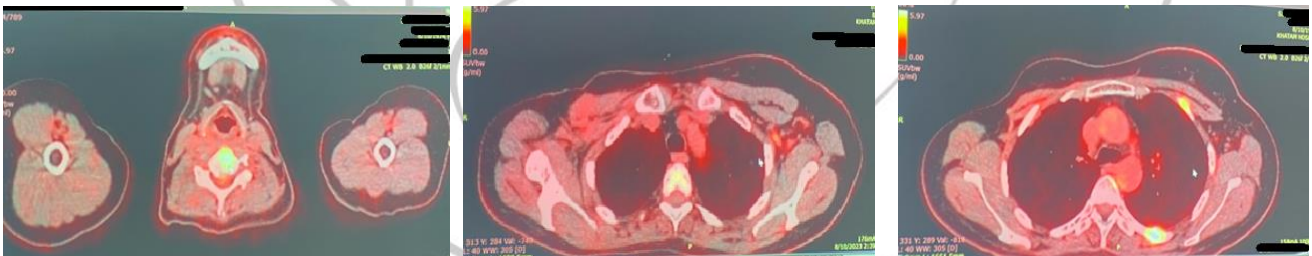

Figure1, 2, 3: Vertebra and Rib Metastatic lesions