

Date: 12.08.2023; 1402/05/21

Patient's Name: H.S

Responsible Physician: Dr.Esphandbod

Patient presentation: A 34 year-old woman known case of right Breast cancer

CNB: IDC, ER: positive, PR: positive, HER-2: positive.

MRI: 22mm mass at 9 o'clock, Non-mass enhancement 70mm toward nipple.

PET scan: Soft tissue density in subcutaneous fat of chest wall.

Question:

What is the treatment plan?

Recommended plan:

- 1- Neoadjuvant Chemotherapy.
- 2- FNA of Axillary Lymph node.

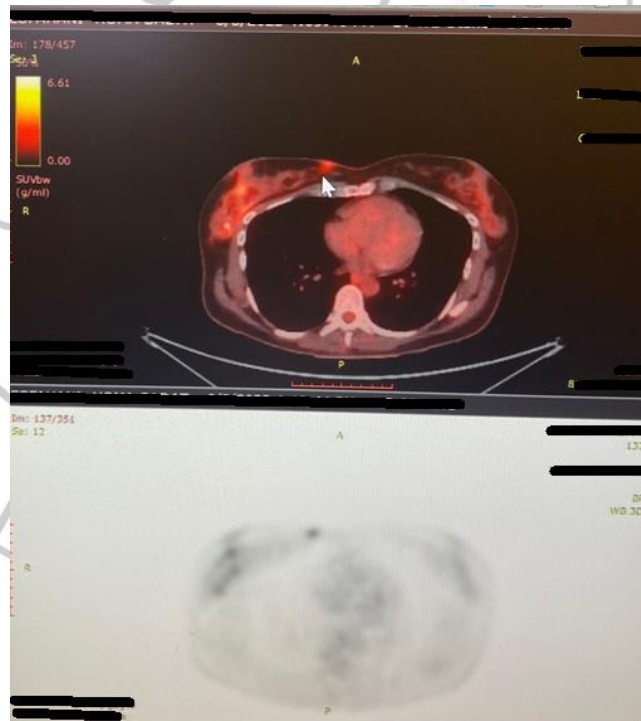

Figure1: PET scan shows subcutaneous lesion (probably tumor involvement)