

Date: 05.08.2023; 1402/05/14

Patient's Name: Z.N

Responsible Physician: Dr.Esphandbod

Patient presentation: A 74 year-old with that underwent Right MRM and Letrozole intake due to IDC, Luminal. She has recurrence after 4 years, suspicious for Liver Lesions.

MRI review: Suspicious for Metastasis.

Question:

What is the treatment plan?

Recommended plan:

- Liver biopsy.

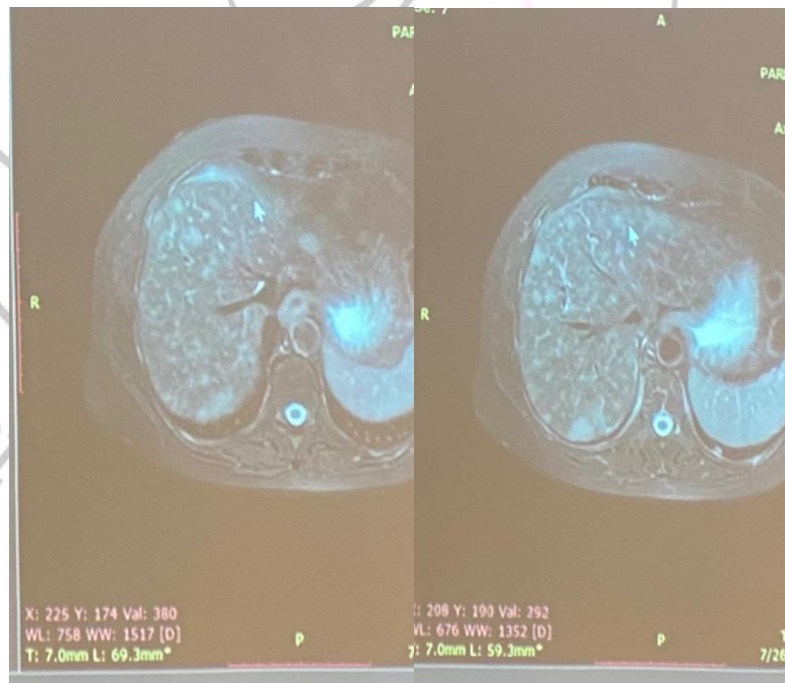

Figure 1, 2: MRI shows Suspicious Liver Lesions