

Date: 29.07.2023; 1402/05/07

Patient's Name: S.M

Responsible Physician: Dr.Omranipour

Patient presentation: A 70 year-old woman with breast cancer (IHC is not ready) with poor performance Status and history of CABG and coronary stent.

CT scan: Bilateral Kidney masses in favor of inflammatory process.

Question:

What is the treatment plan?

Recommended plan:

- Abdomen MRI with contrast and diffusion.

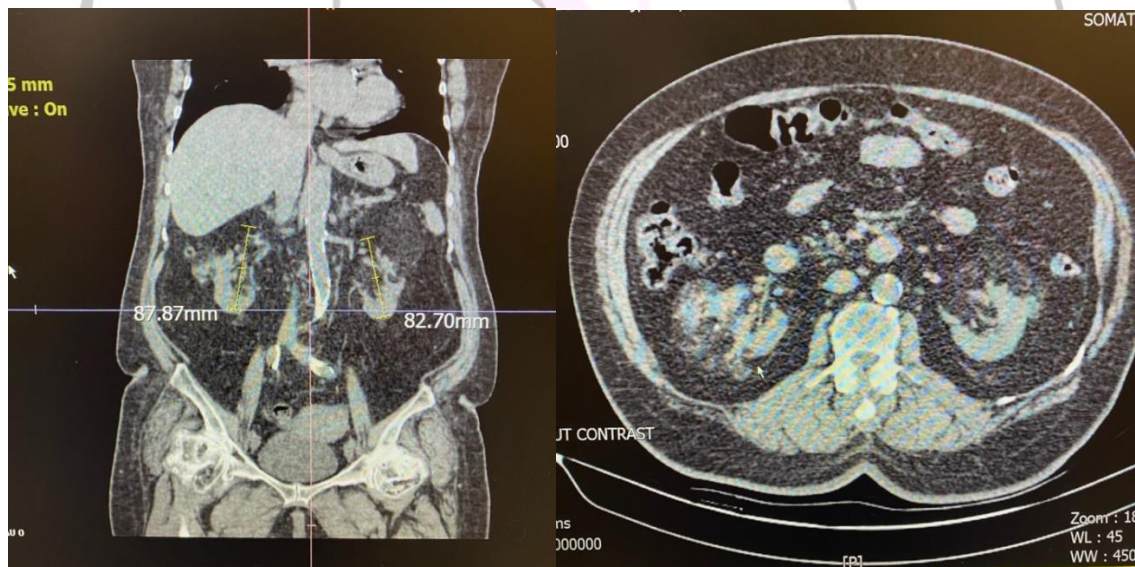

Figure 1, 2- Ct Scan shows Kidney masses and chronic inflammatory process