

**Date:** 24.06.2023; 1402/04/03

**Patient's Name:** A.K

**Responsible Physician:** Dr. Tavakol

**Patient presentation:** A 38 year-old woman with history of left breast cancer, Luminal A, she underwent BCS, SLNB and Tamoxifen intake for 5 years since 1387. Now she has right Breast microcalcification (VAB is done), she underwent Lumpectomy.

**Pathology:** IDC, ER: positive, PR: positive, Ki67:5%, Tumor size: 1.3mm, SLN: negative, Margins: close to DCIS

**Question:**

What is the treatment plan?

**Recommended plan:**

- 1- AI
- 2- Radiotherapy
- 3- Genetic Consultation

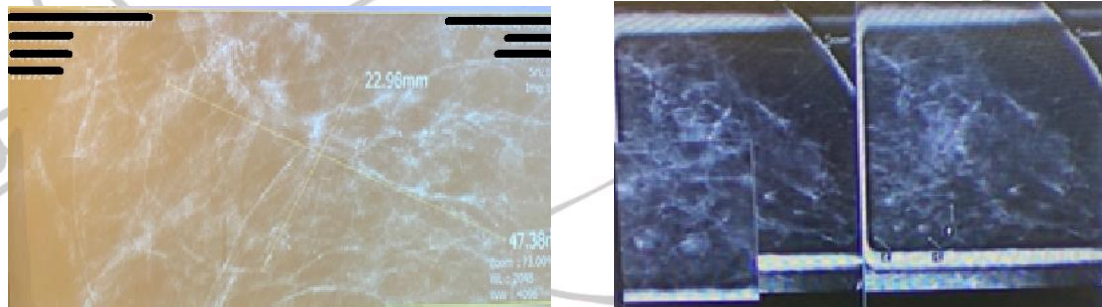

Figure 1, 2: Mammography, Microcalcification.