

Date: 22.07.2023; 1402/04/31

Patient's Name: F.Y

Responsible Physician: Dr.Elahi

Patient presentation: A 52 year-old woman known case of Ovarian metastatic cancer, she underwent TAH-BSO in 1396. She had recurrence in:

Pelvic Lymph nodes in 1397

Skin of thigh in 1401

Left Breast & Skin in 1402

Question:

What is the treatment plan?

Recommended plan:

- Continue Systemic therapy



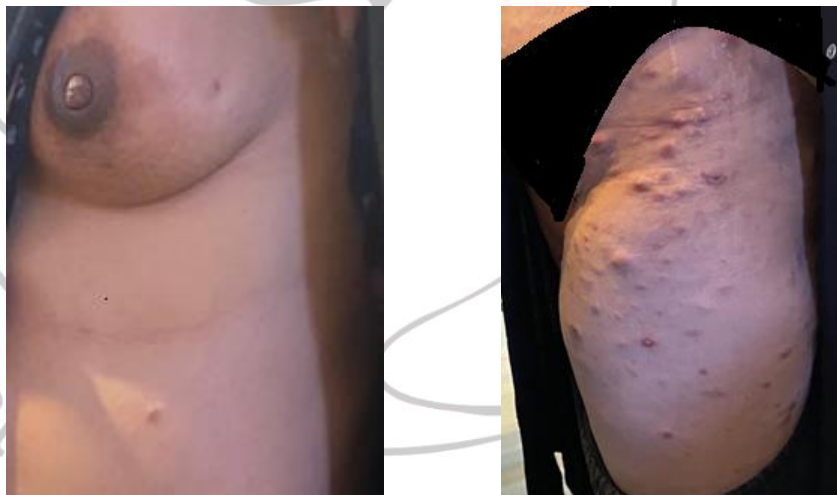

Figure 1, 2: Recurrence in Breast and Skin