

Date: 08.07.2023; 1402/04/17

Patient's Name: S.B

Responsible Physician: Dr.Jalaeefar

Patient presentation: A 54 year-old woman with 54 right Breast cancer and Liver Metastasis (segment 4) one year ago. She underwent Chemotherapy.

CNB: IDC, Tumor size: 65mm, ER: negative, PR: negative, HER-2: positive.

CT scan: No metastasis in Liver, Tumor size: 30mm.

Question:

What is the treatment plan?

Recommended plan:

- 1- Liver MRI
- 2- Surgery for Breast and Liver

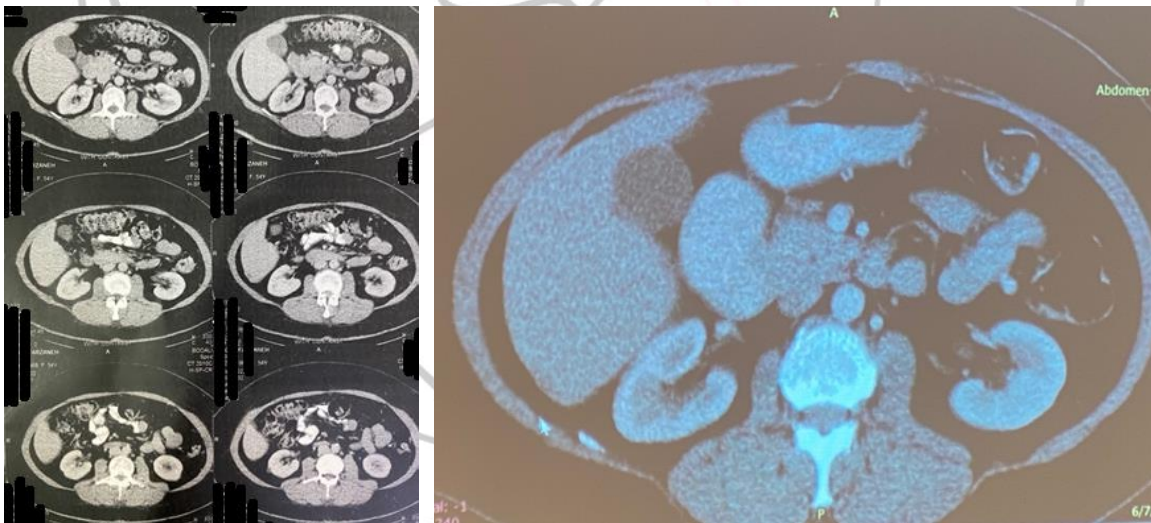

Figure1, 2: Liver lesion pre and post chemotherapy