

Date: 01.07.2023; 1402/04/10

Patient's Name: F.M

Responsible Physician: Dr.Esphandbod

Patient presentation: A 37 year-old woman with left Breast IDC from 2 years ago, she underwent Chemotherapy and Radiotherapy. Ulcer in surgery site, Nipple Areola-complex.

Pathology: IDC, ER: negative, PR: negative, HER-2: positive.

Biopsy: Paget's Disease, Skin satellite Lesions seems unsectable.

Question:

What is the treatment plan?

Recommended plan:

- Surgery if it is feasible.



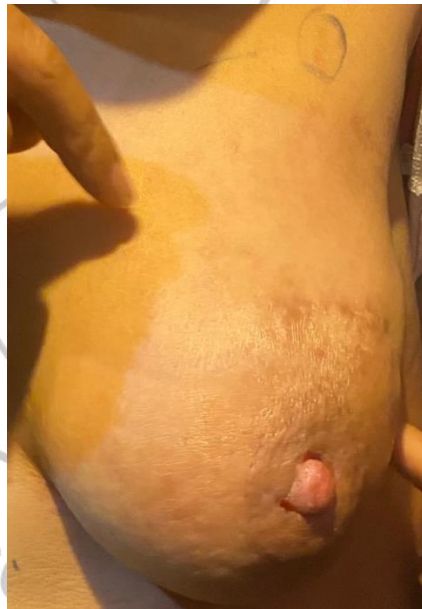

Figure1: Skin lesions in Physical Exam