Date: 01.07.2023; 1402/04/10

Patient's Name: S.N

Responsible Physician: Dr.Mohagheghi

Patient presentation: A 43 year-old woman without family history.

1398:

She had Left Breast medullary carcinoma, Triple negative,

She underwent MRM (Grade: 3, Lymph Node: 6 positive, LVI: positive).

1400:

She had recurrence in chest wall,

She underwent 9 courses of Chemotherapy and Radiotherapy and

No surgeries with complete response.

1401:

She presented with Local recurrence.

## Question:

What is the treatment plan?

## Recommended plan:

- 1- BRCA check and Olaparib
- 2- Immunotherapy

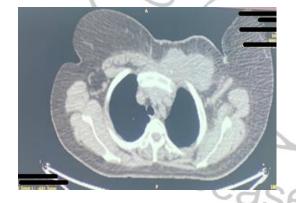

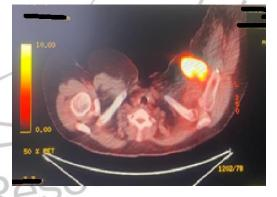

Figure1: CT scan, Chest wall penetration

Figure2: PET scan, Axillary involvement