

Date: 01.07.2023; 1402/04/10

Patient's Name: K.F

Responsible Physician: Dr.Esphandbod

Patient presentation: A 55 year-old woman with right Locally advanced Breast Cancer (LABC) since 2 years ago, she underwent Neoadjuvant chemotherapy and MRM.

CNB: ER: negative, PR: negative, HER-2: positive.

Sonography: Right 10mm Axillary Lymph node.

PET scan: Negative.

Question:

What is the treatment approach?

Recommended plan:

- Sonography of Axilla 3 months later.



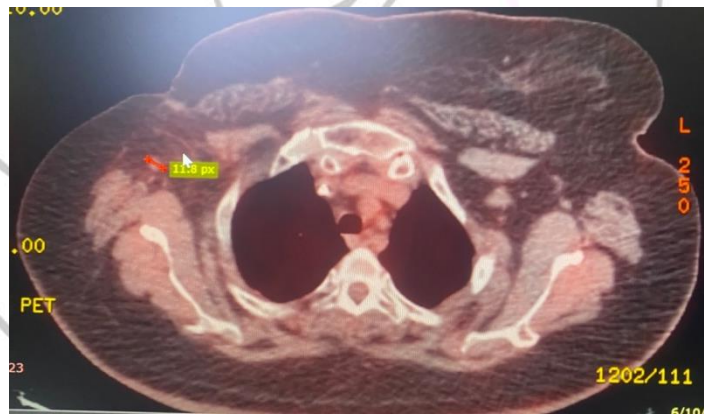

Figure1: PET scan shows no activity in Lymph node