

**Date:** 01.07.2023; 1402/04/10

**Patient's Name:** S.B

**Responsible Physician:** Dr.Tavakol

**Patient presentation:** A 39 year-old woman with 3cm left Breast mass and skin lesions on physical exam.

**CNB:** IDC, ER: positive, PR: positive, HER-2: negative.

**Question:**

What is the treatment plan?

**Recommended plan:**

- Mastectomy

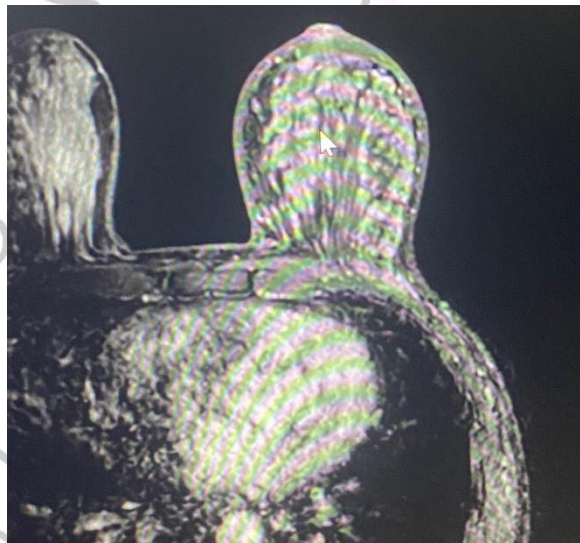

Figure1: Breast MRI shows diffuse enhancement.