

Date: 08.13.2022; 1401/05/22

Patient's Name: F.H

Responsible Physician: Dr.Esfandbod

Patient presentation: A 50 year-old woman known case of left breast cancer that BCS and chemoradiotherapy were done for her

After her treatment she presented with recurrence then mastectomy was done for her

PET-scan: A 12 mm mass with hyperactivity at pectoral muscle

Question:

What is the next plan?

Recommended plan:

1-Thoracic sonography is recommended.

2-CNB of pectoral mass is suggested.



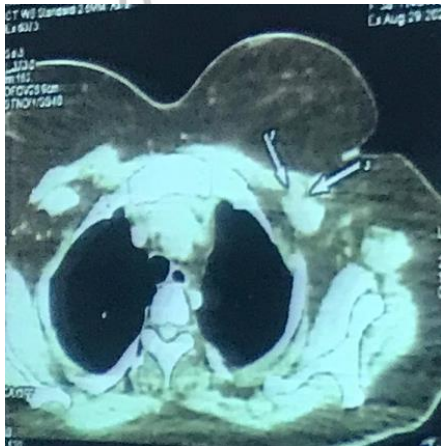

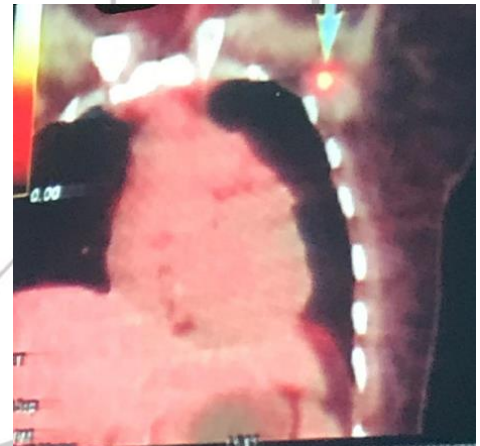

st Disease Research