

Date: 15.05.2021; 1400.02.25

Patient's Name: B.B

Responsible Physician: Dr. Vasigh

Patient presentation: A 56 year-old woman with left advanced breast cancer and left upper external pain and Lymphedema who underwent NAC, then mastectomy about two months ago and upper external movement disorder and wrist drop before RT and triple nerve deficit in NCV.

FH:negative

CNBx: IDC, Her2 +, ER+,

Surgical Pathology: IDC, 1.5cm T Residue, 4/5 LN, Deep margin involved

Question:

What is the next plan?

Recommendation:

- 1.Brachial XRT.
- 2.Herceptin & Xeloda.

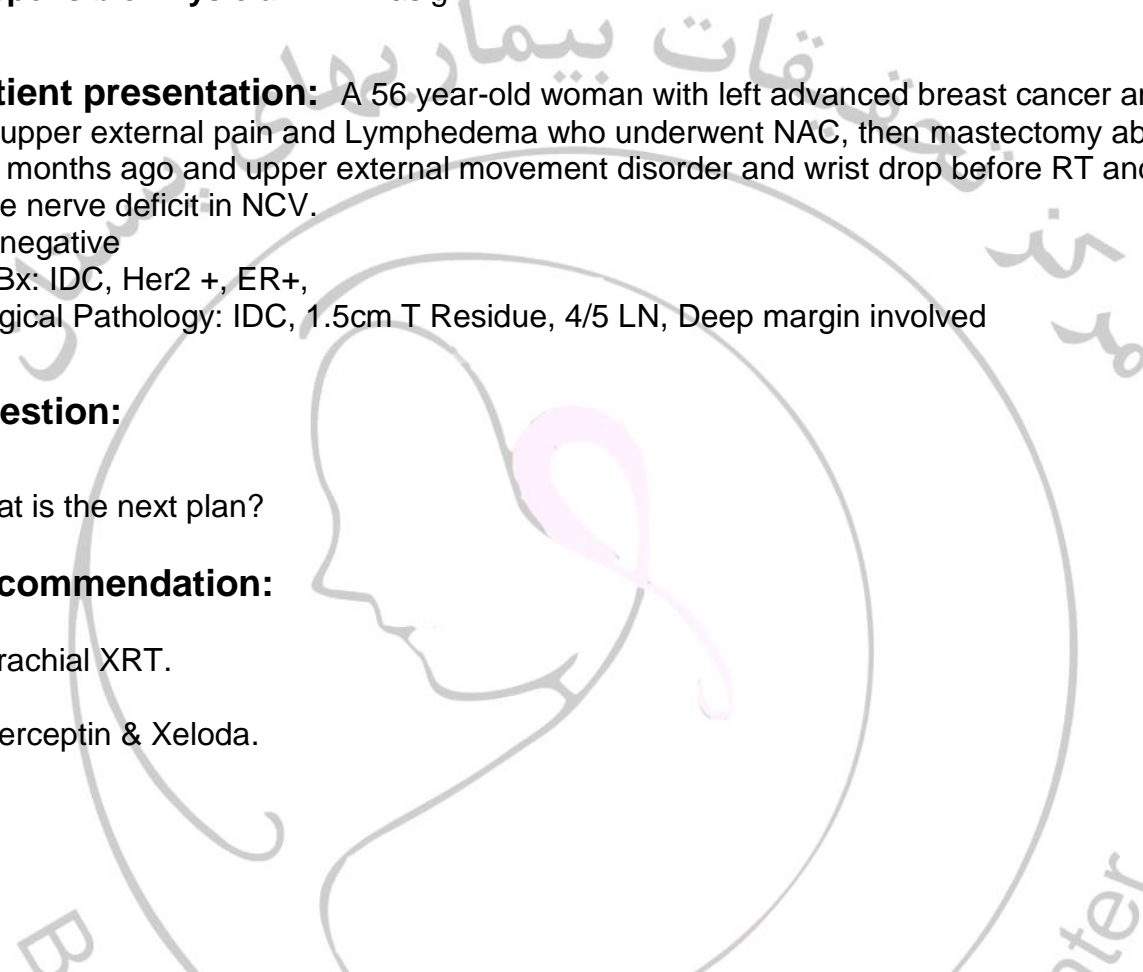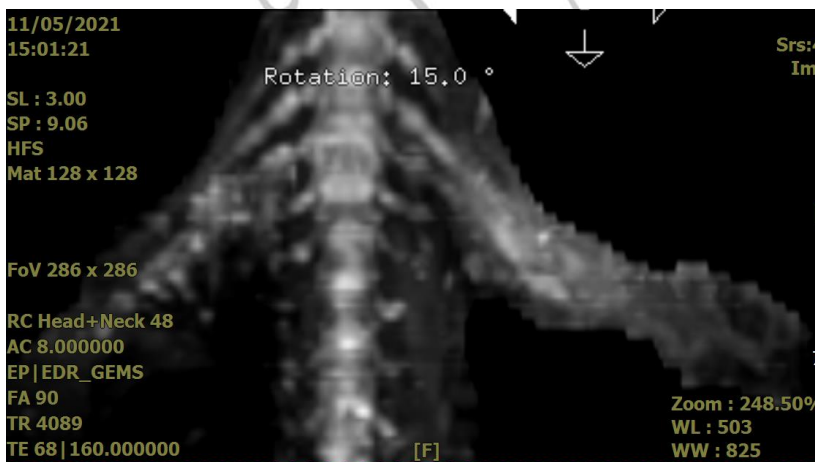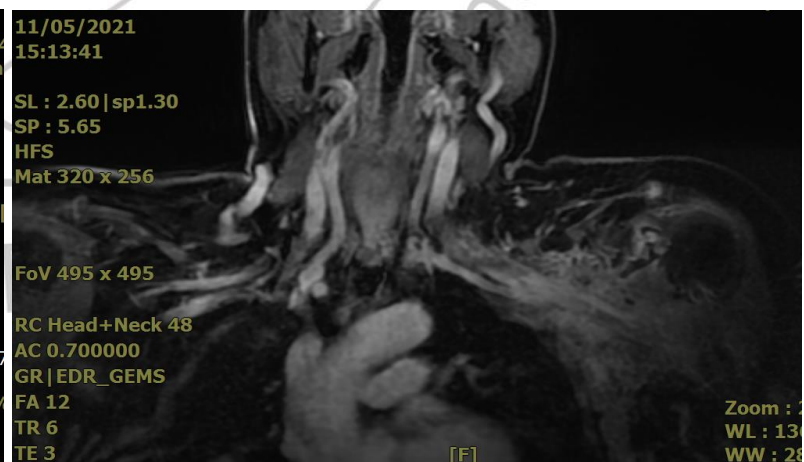

تقنيات بیمار دهن

