

Date: 03.07.2021; 1400.04.12

Patient's Name: B.A

Responsible Physician: Dr.Miri

Patient presentation:

A 61year-old woman with right breast low-grade tumor since 14 years ago without any treatment who had multiple metastases and underwent chemotherapy since last year

Physical exam: Right breast UIQ T4 mass with neck involvement and adherent to sternum and right matted axillary lymph nodes

Bone scan: multiple bone metastases

Breast Biopsy: IDC, ER+, PR+,HER2-, Ki67 14-16%

CT: collapse Fracture in T3/7

Question:

What is the next plan?

Is toilet mastectomy recommended?

Recommendation:

1. Hormone therapy is recommended(no surgery).
2. Whole spine and femor MRI and Radiotherapy is recommended if any bone lesions were reported.

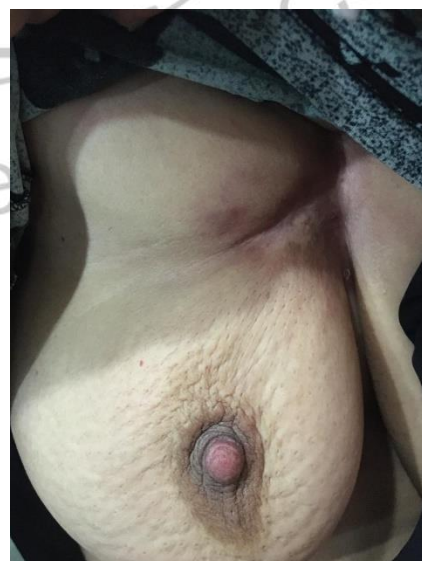

مرکز تحقیقات بیماریهای پستان



Breast Disease Research Center